A Rare Case: Tuberculous Peritonitis, Encapsulating Peritoneal Sclerosis, and Incisional Hernia in Continuous Ambulatory Peritoneal Dialysis Patient

by Mohammad Rudiansyah

Submission date: 19-May-2022 01:13PM (UTC-0400)

Submission ID: 1839970621

File name: A Rare Case Tuberculous.pdf (984.12K)

Word count: 3449

Character count: 20510

Scientific Foundation SPIROSKI, Skopje, Republic of Macedonia
Access Macedonian Journal of Medical Sciences. 2021 Aug 21; 9(C):128-132.
21/doi.org/10.3889/cam/ms.2021.6726
eISSN: 1857-9655
Category: C - Case Reports
Section: Case Report internal Medicine



OPEN ACCESS

A Rare Case: Tuberculous Peritonitis, Encapsulating Peritoneal Sclerosis, and Incisional Hernia in Continuous Ambulatory Peritoneal Dialysis Patient

Enita R. Kurniaatmaja¹, Ria Bandiara²0, Ika Kustiyah Oktaviyanti³, Mohammad Rudiansyah¹*0

¹Department of Internal Medicine, Division of Nephrology and Hypertension, Faculty of Medicine, Universitas Lambung Mangkurat, Ulin General Hospital, Banjarmasin, Indonesia; ²Department of Internal Medicine, Division of Nephrology and Hypertension, Faculty of Medicine, Universitas Padjadjaran, Hasan Sadikin Hospital, Bandung, Indonesia; ³Department of Anatomy Pathology, Faculty of Medicine, Universitas Lambung Mangkurat, Ulin General Hospital, Banjarmasin, Indonesia

Edited by: Ksenija Bogoeva-Kostovska
Citation: Kurniaalmaja ER, Bandiara R, Oktaviyanti IK,
Audiansyah M. A Rare Case: Tuberculous Penglish
Encapsulating Peritoneal Sciencis, and Indiosional Praina
in Continuous Ambulatory Peritoneal Dialysis Patient,
Open Access Mascal Med Sci. 2022 Aug 21; 9(0): 126-132.
https://doi.org/10.388/damjima.2021.6726
Genapoulating Peritoneal California Peritoneal dialysis
Corres pondence: Mohammad Rudiansyah, Division
of Neptrology and Hippertension, Department of Internal
Medione, Faculty of Medione, Universitas Lamburg
Mangkurat/Universitation, Peritoneal dialysis
Received: 26-Jun-2021
Revised: 07-Alig-2021
Accepted: 11-Aug-2021
Accepted: 11-Aug-2021
Thit: © 2021 Enita R. Kurniaatmaja, Ris Bandiara,
a Kustiyah Oktaviyani, Mohammad Rudiansyah,
Funding: This research of dio rior receive any financial
support
Competing interests: The authors have declared that no
competing interests: The authors have declared that no
competing interests: The sumbors have declared that no
competing interests exists.

Abstract

BACKGROUND: Peritonitis is the most common infectious complication of peritoneal dialysis (PD) with an estimated ratio of 1:20–30 patients per month. In addition, less than 3% cases are due to Mycobacteria, although not all are caused by Mycobacteria tuberculosis. Therefore, specific examinations are needed for proper diagnosis. Encapsulating intoneal sclerosis (EPS), another rare complication of PD, accounts for 0.7–13.6 per 1000 patients per year.

CASE REPORT: A 37-year-old man undergoing PD, with complaints of intermittent abdominal pain and cloudy fluid, followed by nausea, vomiting, and constipation. Furthermore, visible protrusion was observed on the abdominal wall due to the wound from the Tenckhoff catheter insertion surgery. This is clearly comprehended as the patient sits or stands but disappears on lying down. Along with the condition, continuous ambulatory PD (CAPD) ultrafiltration ability decreases, rough defecation occurs, with a hard sensation on the lower right abdomen. Moreover, the patient had earlier suffered peritonitis for the 3rd time. The results of the dialysate fluid analysis showed a cloudy liquid coloration, as the number of cells 278, polymorphonuclear 87, mononuclear 13, Ziehl-Neelsen +1 and acid-resistant bacteria +3 staining, including GeneXpert MTB/RIF, were positive. Furthermore, abdominal computed tomography (CT) scan revealed a thick peritoneum, partly with calcification, air-filled intestinal, dilated colon with wall thickening. Furthermore, the mesentery lining the liver and intestine were observed to be dense with multiple calcifications to support an EPS. Definitive diagnosis is confirmed by laparotomy and/or laparoscopy, but CT scan provides an alternative. Subsequently, CAPD utilization is discontinued and switched to renal replacement therapy to hemodialysis twice a week due to several complications associated with PD, ranging from recurrent peritonitis, tuberculous peritonitis, EPS, and incisional hemias responsible for an ineffective PD ultrafiltration.

CONCLUSION: At present, the combination of clinical symptoms, radiology, and medical pathology remains the key to diagnosing tuberculous peritonitis and EPS. Consequently, prompt and precise analysis determines a good prognosis.

Introduction

Peritonitis is perceived as one of the most common infectious complications in peritoneal dialysis (PD) with estimated frequency of 1: 20-30 patients per month and mortality rate of 15–18% [1]. The condition is possibly caused by mycobacteria, although in rare proportion (<3%). However, countries in Asia and Africa show a higher prevalence, but not all the infections are due to *Mycobacteria tuberculosis* (Mtb). Therefore, specific tests are needed for proper diagnosis [2].

Similarly, encapsulating peritoneal sclerosis (EPS), an uncommon complication of PD with incident rate varying from 0.7 to 13.6 per 1000 patients per year. The condition causes ultrafiltration failure and intestinal obstruction, although in rare cases, and is associated with significant morbidity and high mortality [3].

This case is further discussed by a patient with tuberculous encapsulating peritonitis, EPS, and

incisional hernia. The importance of the subject matter is due to an uncommon occurrence, termed the presence of multiple complications in end-stage kidney disease patients undergoing continuous ambulatory PD (CAPD) and requires comprehensive management.

Case Illustration

A male, 37 years old, arrived the Emergency Room at Ulin Hospital Banjarmasin, Indonesia, with severe recurrent abdominal pain, but then extended beyond the region the next day. Consequently, complaints are accompanied by a change in the PD fluid to cloudy coloration (Figure 1), followed by nausea, and brownish vomiting up to 5 times. However, within 2 months before hospital admission, the fluid replacement became less effective leading to the



Figure 1: Continuous ambulatory peritoneal dialysis fluid

swelling of both lower legs. This also resulted to a soft, intermittent bulge in the surgical suture area expanding into the abdominal cavity after filling the dialysate and decreases with subsequent drying. The bump is clearly visible as the patient sits or stands but disappears at lying down. Further observations include less appetite, often nauseous, defecates less smoothly, and hard sensation on the lower right abdomen, as well as a 7 kg weight loss in the last 5 months. There was also 2-year history of hemodialysis (HD) with a switch to CAPD for a year. During PD, the patient suffered peritonitis for the 3rd time, with the latest encountered 4 months ago.

Based on physical examination, general condition was moderate, compos mentis, with blood pressure 130/90 mmHg, pulse 114 times/min, breath rate 24 times/min, and body temperature 36.7°C. In addition, the head and neck revealed anemic conjunctiva. On asymmetric thoracic assessment, the right lung breath declined from intercostal space VI downward accompanied by dim percussion. Abdominal inspection reported a parallel surface of the abdominal wall to the chest enclosure, PD catheter (+), and a 5 cm long surgical wound in the linea mediana infraumbilical at a sitting position showed a soft bulge but disappeared on lying down (Figure 2). However, no erythema and exudate were discovered around the PD catheter exit site, although, auscultation highlighted a decline in bowel sounds. On palpation, tenderness was observed in all abdomen areas, while on the extremities, pitting edema was in both legs (Figure 3).

The initial laboratory results confirmed anemia (Hemoglobin 7.6 g/dl), and the abdominal radiology analysis of 3 positions showed chest pleural effusion and suspected ascites, but no cardiomegaly.

Based on dialysate fluid analysis (Table 1), cloudy white effluent and Ziehl-Neelsen (ZN) +1 staining were obtained and then confirmed by checking the dialysate fluid acid-resistant bacteria (ARB) to achieve +3. Furthermore, the GeneXpert MTB/RIF examination of dialysate fluid Mtb detected, rifampicin

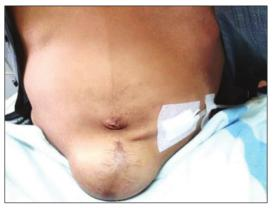

Figure 2: Incisional hernia

sensitive, although, the culture did not record any bacterial growth. Pleural fluid analysis results suggest a transudate, with no bacterial growth (Table 2).

An abdominal computed tomography (CT) scan, without contrast, revealed chronic processing of both kidneys with ascites, therefore supporting sclerosing encapsulating peritonitis (SEP) underlying

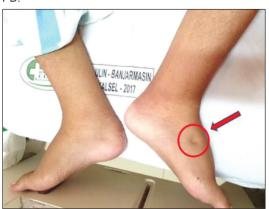

Figure 3: Leg edema

Discussion

Tuberculous peritonitis is one of the most common infectious complications in PD (DP) with estimated frequency of 1: 20-30 patients per month and a mortality rate of 15-18% [1]. Clinical symptoms include cloudy dialysate fluid, abdominal pain, fever, constipation, and diar133 a. In addition, proper diagnosis is achievable based on at least two of the following criteria: (1) Abdominal pain with or without c 5 udy dialysis effluent, (2) calculated dialysate cells $>100/\mu L$ or $> 0.1 \times 10^{9} L$ (after a residence time of C - Case Reports Case Report in Internal Medicine

Table 1: Dialysate fluid analysis

Variables	13/8/19	19/8/19	20/8/19	
Glucose	655	641		
Lactate dehydrogenase	127	190		
Albumin	0.4	0.4		
Color	White	No color		
Clarity	Cloudy	Cloudy		
Smell	Odorless	Odorless		
Gram stain	Not found	Not found		
Ziehl-Neelsen stain	Positive	Positive		
Erythrocyte	0.001	0.001		
Leukocyte	278	301		
Polymorphonuclear	87	82		
Mononuclear	13	18		
Acid-resistant bacteria stain		+3/Positive		
GeneXpert MTB/RIF			Mth detected	rifampicin sensitive

*MTB: Mycobacteria tuberculosis, RIF: Rifampicin.

at least 2 h), with the number of polymorph nuclear cells >50%, and (3) obtained a positive dialysate culture [4].

Table 2: Pleural fluid analysis

Variables	Results
Glucose	43
Lactate dehydrogenase	273
Albumin	1.3
Color	Yellow
Clarity	Cloudy
Smell	Odorless
Clot	Positive
Gram stain	Not found
Ziehl-Neelsen stain	Negative
Erythrocyte	0.001
Leukocytes	21
Polymorphonuclear	14%
Mononuclear	86%

In this case, a complaint of abdominal pain was involved accompanied by a change in the dialysate fluid to cloudy coloration. This observation does not necessarily reflect peritonitis, but any cloudy effluent is treated as a potential suspect, despite other differential diagnoses. However, a solid confirmation is dependent on the examination of cell counts and peritoneal fluid culture. Based on peritoneal fluid analysis, the dialysis effluent changed to cloudy white, with a cell count of 278, therefore peritonitis diagnosis is successful [2].

In rare situation (<3%), peritonitis is also caused by mycobacteria, but not all the infections are due to Mtb. However, specific tests are needed for complete diagnosis [2]. Suspicion of tuberculous peritonitis is considered in all cases initially identified with bacterial peritonitis, but certain symptoms persist after conventional antibiotic the apy. Therefore, proper examination is deliberated in any patient with refractory peritonitis or relapse with negative bacterial cultures [5], [6].

The results of initial analysis showed ZN stain +1 and then confirmed by checking the ARB stain dialysate fluid to achieved +3. Furthermore, GeneXpert MTB/RIF examination of dialysate fluid Mtb detected, rifampicin sensitive, but the culture did not show any bacterial growth.

There are various tests for definitive diagnosis 4TB peritonitis, ranging from microscopic examination (Ziehl–Neelsen and auramine–rhodamine stains), 4plid media culture, including Lowenstein–Jensen, liquid culture on Middlebrook broth, Mycobacteria growth

indicator tube, polymerase chain reaction (PCR) for gene IS6110, line probe test (Hain Life science, Germany), real-time PCR using single nucleotide polymorphisms, to GeneXpert MTB (Mtb)/RIF (rifampicin resistance) assay [2].

In this case, ZN test was positive and the technique was less sensitive, without the ability to detect resistance. Therefore, with a positive AFB result, further investigation of the peritoneal fluid with GeneXpert MTB/RIF, where the patient showed a positive result, is needed. Moreover, the GeneXpert MTB/RIF examination is known to improve the ability to diagnose TB (pulmonary and extrapulmonary), as well as additional information on rifampin resistance [2].

The presentation of peritoneal TB tends to vary between DP and HD patients, where the occurrence in DP appeared in the form of peritonitis without improvement, while as ascites in HD. In this case, the possibility of TB preceded by pulmonary tuberculosis has been considered, and the results of a thorax X-ray examination indicated a right pleural effusion [7]. However, after confirmation through an effusion fluid analysis and culture assessment, negative evaluations were obtained. Therefore, based on all the supporting data above, a diagnosis of tuberculous peritonitis was validated.

EPS is a rare complication of PD, characterized by fibrosis and intraperitoneal inflammation leading to the enlargement of the bowel loops. However, the incidence varies between 0.7 and 13.6 per 1000 patients per year and possibly causes ultrafiltration failure and intestinal obstruction in association with significant morbidity and high mortality [3].

There are two types of EPS, primary, and secondary. The primary is caused by idiopathic while the secondary is often associated with abdominal tuberculosis, use of beta-blockers (Practolol), PD, liver cirrhosis, sarcoidosis, systemic lupus erythematosus, ventriculoperitoneal and peritoneovenous shunt, abdominal surgery history, intraperitoneal chemotherapy, endometriosis, and gastrointestinal malignancies [8].

The major risk factors for EPS are PD duration and recurrent peritonitis. Meanwhile, other conditions, including the use of specific dialysate fluids (of higher glucose concentration, use of acetate as a dialysate buffer, and bio-incompatible), drugs, e.g., beta-blockers and calcineurin inhibitors, as well as decreased ultrafiltration and increased dissolved substance transport are considered possible risk factors [2].

Furthermore, EPS is suspected in patients known to have experienced PD and with specific gastrointestinal symptoms (e.g., abdominal pain, nausea, loss of appetite, constipation, diarrhea, and vomiting) without a clear explanation, reduced ultrafiltration ability, therefore resulting in fluid retention and edema.

Definitive diagnosis is confirmed by laparotomy and/or laparoscopy, indicating a characteristic peritoneum thickening to envelop intestinal contents. However, CT scan is referred as a possible alternative and the results showed calcification of the peritoneum, thickening, and intestine dilation. Intestinal thickening and peritoneal calcification are the most specific features, accompanied by characteristic signs and symptoms [3].

In this case, complaints of nausea, vomiting, decreased appetite, and constipation without improvement after receiving prokinetic therapy and laxatives were common. This was further confirmed by an abdominal CT scan, and the result revealing a thickening of the peritoneum, partly with calcification, air-filled intestinal, dilated colon with wall thickening. The mesentery lining of the liver and intestine appears thick with multiple calcifications (Figure 4) supporting SEP underlying PD. Based on the clinical symptoms and the above support, EPS diagnoses are concluded.

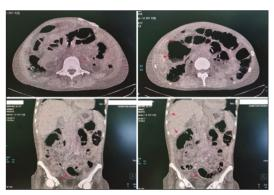

Figure 4: The abdominal computed tomography scan without contrast, peritoneal thickening, and calcification (red arrow)

Tuberculous peritonitis treatment protocols are probably based on general practices but are often initiated with 4 drugs, termed rifampin, isoniazid, pyrazinamide, and anambutol. Isoniazid and rifampin are administered for 12–18 months, along with pyrazinamide and ofloxacin in the first 3 months. Oral pyridoxine (50–100 mg) is dispessed daily to avoid isoniazid-induced neurotoxicity. Ethambutol is associated with a high risk of optic neuritis in dialysis patients therefore is employed with appropriate dose reductions [9].

In this case, the patient received a dagory I antituberculosis drug therapy (OAT), termed 2 months isoniazid, rifampicin, ethambutol, and pyrazinamide followed by 4 months of isoniazid and rifampin, as both were subsequently eliminated by biliary excretion, therefore no dose adjustment was required. However, patients with both renal impairment and kidney failure were administered pyridoxine to prevent peripheral neuropathy while receiving isoniazid. The excretion of ethambutol and pyrazinamide metabolites occurs in the

kidneys, therefore an adjustment in the dose of both drugs is required. Ethambutol is assigned 15 mg/kg body weight (BW) and pyrazinamide 25 mg/kgBW at 3 times per week [10], [11].

The EPS management comprised of medical therapy with tamoxifen and resting the peritoneum (temporary switch to HD). Furthermore, special attention is needed on the nutritional status as well as supportive care [12]. Tamoxifen is dispensed at a dose of 10 mg 3 times a day for a minimum of 3 months, combined with daily prednisone 40 mg for a minimum of 4 months, then tapered for the next 6–8 weeks.

An incisional hernia is a tissue lump formed at the site of the surgical scar healing. This category accounts for 15–20% of all abdominal hernias and tends to occur in any cut in the abdomen (in the median, paramedian, subcostal, McBurney, Pfannenstiel, and flank) depending on the location and size [13].

Midline openings have the highest daturrence (3–20%), and in a systematic review, the risk of an incisional hernia was higher compared to the transverse (relative risk [RR]: 1.77, 95% confidence interval [CI]: 1.09–2.87), and paramedian classes (RR: 3.41, 95% CI: 1.02–11.45) [13]. The vertical cut showed greater risk of hernia than the transverse/oblique, and the upper abdominal incision is more prone to hernia compared to the lower situation. The risk factors for an incisional hernia include patient (e.g., old age, obesity, smoking, malnutrition, immunosuppressive therapy, connective tissue disorders) and technical (wound infection, suboptimal fascia closure, and type of abdominal surgery).

In patients undergoing PD, the presence of hernia influences the dialysis clearance and ultrafiltration, including incisional hernias [14]. A low body mass index accompanied by muscle mass wasting and polycystic kidney disease are suspected risk factors, including increased intra-abdominal pressure, although no strong evidence exists. In all the above-mentioned intentions, corrective surgical intervention is required.

In this case, a soft bulge on the lower abdominal wall is observed by inspection, denoting an incisional hernia in the healing area of the surgical scar. The patient complained of this condition for the last 2 months, and the size of the protrusion increases after filling the dialysate into the peritoneal cavity and decreases after draining. This protrusion is clearly visible as the patient sits or stands but disappears on lying down. Furthermore, there was no visible external leakage of the dialysate along the scar, clearly indicating an incisional hernia condition.

In this case, considering several complications associated with PD, ranging from recurrent peritonitis, tuberculous peritonitis, EPS, and incisional hernia responsible for ineffective PD ultrafiltration, CAPD was discontinued and switched to renal replacement therapy to HD twice a week, as well as installing temporary

C - Case Reports Case Report in Internal Medicine

double lumen catheter access. In addition to receiving category I antituberculous drug therapy and prednisone 40 mg per day, herniorrhaphy surgery and Tenckhoff catheter were also performed by digestive surgery.

Conclusion

This study discussed the case of a 37-year-old man diagnosed with CAPD-related tuberculous peritonitis, EPS, post-herniorrhaphy for incisional hernia indications, hypertension in therapy, inflammatory anemia (improvement), and malnutrition. The combination of clinical symptoms, radiology, and medical pathology remained the key to diagnosing tuberculous peritonitis and EPS. Prompt and precise assessment determines an effective prognosis and medical outcome. However, patients were treated for 24 days without complaints of tightness and abdominal pain. Subsequently, the patient was discharged, with category I antituberculous drug therapy and administered prednisone 40 mg on a daily basis.

References

- Teitelbaum I, Burkart J. Peritoneal dialysis in core curriculum in nephrology. Am J Kidney Dis 2003;42(5):1082-96.
 PMid:14582053
- Rohit A, Abraham G. Peritoneal dialysis related peritonitis due to Mycobacterium spp: A case report and review literature. J Epidemiol Glob Health. 2017;6(4):243-8. https://doi. org/10.1016/j.jegh.2016.06.005
 PMid:27443487
- Burkart JM, Golper TA, Motwani S. Encapsulating Peritoneal Sclerosis in Peritoneal Dialysis Patients; 2019.
- Tao Li PK, Sceto CC, Piraino B, Arteaga J, Fan S, Figueiredo AE, et al. ISPD peritonitis recommendations: 2016 Update on prevention and treatment. Perit Dial Int. 2016;36(5):481-508. https://doi.org/10.3747/pdi.2016.00078

PMid:27282851

- Abraham G, Mathews M, Sekar L, Srikanth A, Sekar U, Soundarajan P. Tuberculous peritonitis in a cohort of continuous ambulatory peritoneal dialysis patients. Perit Dial Int. 2001;21(Suppl 3):S202-4. https://doi. org/10.1177/089686080102103s34
 PMid:11887821
- Rudiansyah M, Lubis L, Bandiara R, Supriyadi R, Afiatin, Gondodiputro RS, et al. Java barb fish gallbladder-induced acute kidney injury and ischemic acute hepatic failure. Kidney Int Rep. 2020;5(5):751-3. https://doi.org/10.1016/j.ekir.2020.03.014 PMid:32405599
- Vikrant S. Tuberculosis in dialysis: Clinical spectrum and outcome from an endemic region. Hemodial Int. 2019;23(1):88-92. https:// doi.org/10.1111/hdi.12693
 - PMid:30289617
- Anand U, Kumar R, Priyadarshi RN, Kumar B. Primary encapsulating peritoneal sclerosis in a tuberculosis-endemic region. JGH Open. 2019;3(4):349-52. https://doi.org/10.1002/ jgh3.12161
 - PMid:31406931
- LuiSL, ChanTM, LaiKN, LoWK. Tuberculous and fung alperitonitis in patients undergoing continuous ambulatory peritoneal dialysis. Peritoneal Dialysis Int. 2007;27(Suppl 2):S263-6. https://doi.org/10.1177/089686080702702s45
 PMid:17556316
- Milburn H, Ashman N, Davies P, Doffman S, Drobniewski F, Khoo S, et al. Guidelines for the prevention and management of Mycobacterium tuberculosis infection and disease in adult patients with chronic kidney disease. Thorax. 2010;65(6):559-70. https://doi.org/10.1136/thx.2009.133173
 PMid:20522863
- Guideline Treatment of Tuberculosis in Renal Disease, Version 3.0. Queensland Health; 2017. Available at:: https://www.health. qld.gov.au/__data/assets/pdf_file/0024/444507/tb-guidelinerenal.pdf. [Last accessed on 2021 Apr 26].
- Rudiansyah M, Bandiara R, Supriyadi R, Lubis L, Kumiaatmaja E, Nur'amin HW, et al. The severe varicella zoster infection with kidney transplant patient using immunosuppressant. Int J Pharm Res. 2021;13(1):852-7.
- Brooks DC, Rosen M, Chen W. Clinical Features, Diagnosis, and Prevention of Incisional Hernias; 2019.
- Balda S, Power A, Pappalois V, Brown E. Impact of hernias on peritoneal dialysis technique survival and residual renal function. Perit Dial Int. 2013;33(6):629-34. https://doi.org/10.3747/ pdi.2012.00255

PMid:24179105

A Rare Case: Tuberculous Peritonitis, Encapsulating Peritoneal Sclerosis, and Incisional Hernia in Continuous Ambulatory Peritoneal Dialysis Patient

ORIGINALITY REPORT

13% SIMILARITY INDEX

10%
INTERNET SOURCES

11%
PUBLICATIONS

4% STUDENT PAPERS

PRIMARY SOURCES

Ashraf Elsayed Sileem, Ahmed Ali, Hanan Elnahas, Ahmed M. Gouda. "Comparing the Asthma Control and Anti-inflammatory Effects of Different Fixed Combinations of Inhaled Corticosteroids Plus Long-acting Beta 2 Agonist; A Randomized Clinical Trial", Open Access Macedonian Journal of Medical Sciences, 2021

andiara Lilik Sukesi Astried Indrasari 4

Ria Bandiara, Lilik Sukesi, Astried Indrasari, Iceu Dimas Kulsum, Mohammad Rudiansyah. "The Relationship between Nutritional Status and Latent Tuberculosis in Routine Hemodialysis", Open Access Macedonian Journal of Medical Sciences, 2021

Publication

Publication

academic-accelerator.com

1 %

4

s3-eu-west-1.amazonaws.com

Internet Source

Macedonian Journal of Medical Sciences, 2021

Publication

- Irma Ruslina Defi, Andre Andre, Sunaryo Barki Sastradimadja, Ahmad Faried. "Case Report: Lesson Learned from Rehabilitation Medicine Point of View for an Elderly with Normal Pressure Hydrocephalus", Open Access Macedonian Journal of Medical Sciences, 2021
- 1 %

Pan Fang, Jia Lu, Ying-Hong Liu, Hong-Mei Deng, Lei Zhang, Hong-Qing Zhang. "Benefit of an operating vehicle preventing peritonitis in peritoneal dialysis patients: a retrospective, case–controlled study", International Urology

1 %

Publication

and Nephrology, 2018

Fatima Muratova, Zhanna Mussabekova,
Maxut Kazymov, Viktor Sturov. "A Rare Case
of Severe Hemophilia B Combined with
Hematomesenchymal Dysplasia", Open
Access Macedonian Journal of Medical
Sciences, 2021

1 %

Publication

Wanhong Lu, Bonnie Ching-Ha Kwan, Kai Ming Chow, Wing-Fai Pang, Chi Bon Leung, Philip Kam-To Li, Cheuk Chun Szeto. "Peritoneal dialysis-related peritonitis caused by Pseudomonas species: Insight from a post-millennial case series", PLOS ONE, 2018

<1%

Publication

Exclude quotes

On

Exclude matches

< 15 words

Exclude bibliography On